

Schwannoma of the nasal cavity: A case report and a review

**Esraa M. A. Mosalleum,
Vincent M. Phillips¹**

Division of Oral and Maxillofacial Pathology, Faculty of Dentistry, Tygerberg Hospital, National Health Laboratory Service, University of The Western Cape, ¹Department of Forensic dentistry and Dental and Maxillofacial Radiology, The University of the Western Cape, Cape Town, South Africa

Abstract

Nasal polyps constitute the clinical presentation of a variety of soft tissue lesions involving the nose. Benign nerve sheath tumors are rare lesions that can present in the nasal cavity. Herein, we present a rare case of nasal schwannoma, and we review the clinical and the radiological features of cases published as nasal cavity schwannoma in the English literature. Extensive PubMed search revealed only 17 cases of schwannoma of the nasal cavity reported during the period 2000–2013. The mean age of presentation was 39 years, and a female predilection was observed. The main radiological feature was a homogenous well circumscribed mass on plain radiography with intermediate intensity on T1-weighted and T2-weighted and homogenous enhancement on contrast magnetic resonance imaging. No invasive growth pattern or cranial extension was reported. The histological features of nasal cavity schwannomas were similar to their soft tissue counterparts. The literature shows that malignant cases are rare.

Key words: Differential diagnosis, nasal cavity, schwannoma

INTRODUCTION

The nasal cavity is a common site for polypoid lesions, particularly those of inflammatory nature, however nerve sheath tumours are a rare presentation. Most of these lesions arise from the branches of the trigeminal nerve. The pathologists should be aware of such a presentation in this rare location. Careful assessment of these lesions is important to exclude malignancy.

CASE REPORT

A 38-year-old female presented with a nasal growth for 2 months. Rhinoscopy disclosed a polypoid mass involving the left nasal cavity. The clinical diagnosis suggested a pyogenic granuloma. Computed tomography revealed a

well circumscribed soft tissue mass involving the left nasal vestibule. The lesion caused mild erosion of the adjacent maxillary wall and the nasal septum [Figure 1a and b]. There was no involvement of the paranasal sinuses or the surrounding soft tissue, and the radiological findings favored a benign process. The lesion was removed in pieces by endoscopy and submitted for histological evaluation. The microscopy showed a spindled cell neoplasm with vague hypocellular and hypercellular arrangement [Figure 2a-c]. There were no typical verucay bodies and focal symplastic (degenerative ancient) change in the form of random mild cytological atypia was seen. There was neither necrosis nor increased mitotic activity. Multiple thick walled vascular spaces and a scattering of chronic inflammatory cells were seen within the lesion. The tumor cells were diffusely immunoreactive for S100 Protein confirming the Schwann cell origin of the cells [Figure 2d]. No immunoreactivity was observed for cytokeratins, desmin, smooth muscle actin (SMA), epithelial membrane antigen (EMA), neurofilament (NF) or HMB45. A diagnosis of schwannoma with symplastic (ancient) change was made.

The postoperative period was uneventful, and the patient remained free of recurrent lesion 10 months postoperatively.

Access this article online

Quick Response Code:



Website:
www.sudanmedicalmonitor.org

DOI:
10.4103/1858-5000.157509

Address for correspondence:

Dr. Esraa M. A. Mosalleum, Division of Oral and Maxillofacial Pathology, Tygerberg Hospital, National Health Laboratory Service, University of the Western Cape, Cape Town, South Africa. E-mail: esra.mosalleum4@gmail.com

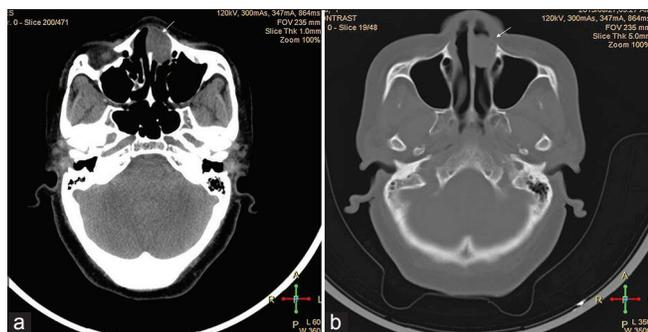

Figure 1: (a) Coronal bony window that reveals a soft tissue mass involving the left nasal vestibule (arrows), the mass causes erosion of the adjacent maxilla and bony septum (b) coronal soft tissue window, reveals a soft tissue mass involving the left nasal vestibule (arrows), the mass causes erosion of the adjacent maxilla and bony septum

DISCUSSION

Schwannomas are benign nerve sheath tumors. Involvement of the sinonasal region is a rare presentation.^[1-9] Malignant counterparts have been rarely described.^[4,8,9] Schwannomas occurring in the head and neck accounted for 25–45% of cases, of which only 4% involved the sinonasal tract.^[2,4] The lesion originates from branches of the trigeminal nerve.^[4] Symptoms of sinonasal schwannomas resemble other common inflammatory sinonasal conditions such as polyps, mucocele or sinusitis.^[2] The most frequent presenting symptom is nasal obstruction. Less frequent symptoms include exophthalmos, facial swelling, cranial nerve palsy and visual disturbances.^[2,3,5-7] Schwannomas originating from the nasal septum tend to be more symptomatic when compared to schwannomas of the paranasal sinuses due to the confined area of the nasal cavity.^[10] Berlucchi *et al.*, reviewed the cases published on schwannomas of the nasal septum.^[3] Herein, we review the clinical and the radiological presentation of the previous cases published on nasal cavity schwannoma since 2000 [Table 1].^[2,4,7,10-16] Only 17 cases were reported during the period 2000–2013 in PubMed. The mean age of presentation of nasal cavity schwannoma was 39 years; ranging from 11 to 82 years. Female predilection was observed with F: M ratio of 1.8:1. 4 cases (23%) originated from the nasal septum. The principal clinical presentation was nasal obstruction followed by epistaxis with rare cases of dysphonia, insomnia and rhinorrhea. Most of the cases were related to the nasal septum, which often showed deviation. The radiological features were mainly of a well-circumscribed homogeneous soft tissue mass that may extend to the paranasal sinuses and the nasopharynx with no destructive growth. Hu *et al.*^[6] studied the magnetic resonance imaging of nasal schwannoma in a series of 5 cases. They found that these tumors have an intermediate intensity on T1-weighted and T2-weighted;

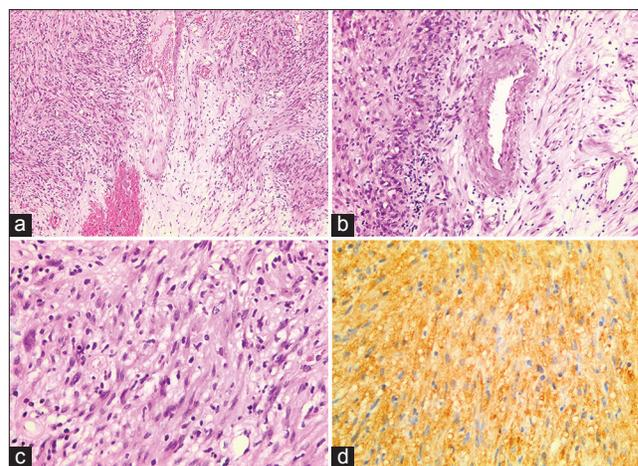

Figure 2: (a) Spindle cell proliferation in hypocellular and hypercellular zonation (x10 objective) (b) Thick walled vascular spaces and vague palisading of tumour cells (x20 objective) (c) The cells show random mild cytological atypia. No increased mitotic activity or necrosis (x40 objective) (d) S100 shows diffuse positivity (x40 objective)

with sometimes higher intensity on T2-weighted. Homogenous enhancement was seen after contrast. Follow-up of the cases revealed that the lesion was unlikely to recur, which reflects the indolent nature of the neoplasm.

The histological differential diagnosis of sinonasal schwannomas includes lesions characterized by spindle cells that include the following:

Neurofibroma; a benign peripheral nerve tumor composed of Schwann cells, perineural cells and intra-neural fibroblasts. The tumor is also characterized by myxoid matrix and scattered mast cells. Immunohistochemically neurofibromas are reactive to S100 protein, EMA and NF. Diffuse neurofibroma is a distinctive variant of neurofibroma characterized by spindled cells embedded in a fibro-myxoid stroma, the tumor infiltrates adjacent fat creating a honeycomb pattern. Wagner-Meissner bodies are also seen in diffuse neurofibroma. This form of neurofibroma is more common in subcutaneous locations.

Ectopic or secondary meningiomas of the sinonasal cavity are mainly meningotheial or transitional type and rarely the fibroblastic type.^[3] The tumor cells have a syncytial arrangement with a whorled pattern. The cells have a pseudo-nuclear inclusions and psammoma bodies. Immunoreactivity for EMA can be helpful to exclude the entity.^[3]

Angiofibroma has a characteristic presentation in young males involving the postero-lateral wall of the roof of the nasal cavity. Histologically the lesion is characterized by hyalinized vascular stroma containing stellate and spindled myofibroblasts with numerous mast cells. The vascular

Table 1: Summary of the schwannoma cases involving nasal vestibule

Reference	Age (years)/ gender	Site	Clinical features	Radiological features	Follow-up
Wada <i>et al.</i> , 2001	62/female	Bilateral nasal cavities, ethmoid sinuses and maxillary sinuses	Bilateral nasal obstruction	Enhancing mass in the nasal cavity and bilateral nonenhancing areas in both maxillary sinuses	Free of disease 15 months after surgery
Leu and Chang 2002	UK/female	Nasal vestibule	N/A	N/A	N/A
Leu and Chang 2002	UK/female	Inferior turbinate	N/A	N/A	N/A
Hazarika <i>et al.</i> , 2003	35/female	Right nasal cavity	Bilateral nasal obstruction	Soft tissue mass occupying the right nasal cavity and extending to the maxillary sinus. The nasal septum is deviated	Free of disease 6 months after surgery
Khnifies <i>et al.</i> , 2006	42/female	Left inferior turbinate	Slowly progressive nasal obstruction	Soft tissue mass extending from left inferior turbinate to left nasopharynx	Free of disease 6 months after surgery
Rajagopal <i>et al.</i> , 2006	54/female	Left sided nasal cavity	Left sided nasal obstruction	Homogeneous mass within the mid portion of the nasal cavity suspected to be arising from the nasal septum	No recurrence at 6 months
Gupta <i>et al.</i> , 2008	22/female	Right nasal cavity	Swelling, blockage, and watering from right eye	Well defined homogeneously enhancing lesion involving the right nasal cavity. The mass extends through the cribriform plate to anterior cranial fossa	Free of disease 4 years after surgery
Pagella <i>et al.</i> , 2009	82/male	Left nasal fossa	Recurrent dysphonia	Soft tissue mass occupying the posterior nasal cavity	Free of disease, 5 years after treatment
Jacopo <i>et al.</i> , 2009	20/male	Right nasal fossa and the right ethmoid	Progressive right nasal obstruction and epistaxis	A mass involving the posterior part of the right nasal fossa and the ethmoid complex	Free of disease 8 months after surgery
Ramavat <i>et al.</i> , 2010	11/female	Left nasal cavity, frontal and ethmoid areas	Nasal obstruction and bloody nasal discharge	Soft tissue mass eroding the cribriform plate. The mass was of an intermediate intensity on T1- and T2-weighted images	No evidence of disease 4 months after surgery
Hu <i>et al.</i> 2012	59/male	Right nasal vestibule	N/A	Well defined right nasal vestibule mass with uneven density and mild enhancement	Free of disease 12.8 years
Hu <i>et al.</i> 2012	51/male	Left nasal septum	Nasal bleeding, headache, anosmia and rhinorrhea	Expansile well defined mass involving the left nasal cavity and extending to the left maxillary sinus. The nasal septum is deviated	Free of disease 12.3 years after surgery
Hu <i>et al.</i> 2012	56/male	Left nasal septum	Nasal bleeding	Well defined homogenous mass (1.0 cm × 1.0 cm) involving the left nasal vestibule. Homogenous enhancing on contrast	Free of disease 7.8 years
Hu <i>et al.</i> 2012	48/female	Right nasal septum	Nasal bleeding	2 cm soft tissue mass extending into the nasopharynx with resorption of the nasal septum. The mass is enhancing in - homogeneously	Free of disease in 4.8 years. Died of heart attack
Hu <i>et al.</i> 2012	27/female	Right nasal vestibule	N/A	Well defined soft tissue mass on the right nasal vestibule. Patchy enhancement on contrast	Free of disease 12.7 years
Pauna <i>et al.</i> , 2013	78/male	Right nasal cavity and septum	Nasal obstruction	Nodular low-density homogeneous mass eroding the medial wall of the maxillary sinus	N/A
Ohashi <i>et al.</i> , 2013	31/female	Polypoid lesion on the left nasal cavity	Nasal obstruction, anosmia and headache	Homogenous mass on the left nasal cavity and extending to the ethmoid and sphenoid sinuses	No signs of disease postoperatively

UK: Unknown, N/A: Not available

spaces had variable wall thickness and characterized by staghorn appearance and lack elastic fibres in their walls.

The cells are reactive to vimentin and β -catenin with focal SMA.

Glomangiopericytoma is a distinctive spindle cell lesion of the sinonasal cavity, originating from modified perivascular myoid cells. The tumor cells are uniform spindled to oval cells, densely packed with little intervening collagen. Staghorn capillary vessels with occasional hyalinized walls characterize the vascularity of the lesion. The immunohistochemistry of the cells shows reactivity to SMA, FXIIIa, vimentin and negative immunoreactivity to CD34, Bcl2 and CD99. Focal expression of CD34 and calretinin has been reported in nasal schwannomas.^[5]

Leiomyomas grow in intersecting fascicles of spindled cells. The cells have cigar-shaped nuclei and they appear to have perinuclear halos when the fascicles are visualized in cross-section. Immunohistochemically the cells react to desmin, SMA, calponin and H-caldesmon.

Ancient change in schwannoma could be misinterpreted as a malignant peripheral nerve sheath tumour.^[8] Malignant spindle cell lesions including, spindle cell carcinoma, melanoma and leiomyosarcoma. The absence of fascicular growth, increased mitotic activity and hypercellularity, excludes malignant peripheral nerve sheath tumor. Spindle cell carcinoma contains areas of squamous cell carcinoma or carcinoma-*in-situ* of the overlying epithelium and reacts to cytokeratins and occasionally to vimentin. Desmoplastic malignant melanoma shows reactivity to melanocytic markers. Leiomyosarcoma has a similar morphology and immunohistochemistry to leiomyoma but with more pleomorphism, increased mitotic activity or necrosis.

The treatment of nasal schwannomas involves surgical excision, and the extent of the lesions influences the surgical approach.^[3,8] The importance of the sinonasal endoscopy in the diagnosis and the management has been emphasized.^[2] Preservation of the nerve trunk could prevent postoperative neurological complications.^[4]

CONCLUSION

Schwannomas are benign peripheral nerve sheath tumors that rarely involve the nasal cavity and often present clinically as nasal polyps. The radiology of the lesion usually reflects the indolent nature of this tumor with no bone destruction or soft tissue invasion. The treatment involves complete surgical excision with no reported cases of recurrence after surgery.

ACKNOWLEDGMENTS

The authors thank Dr. M Smith for providing the radiology and Dr. F Bezuidenhout for reviewing the radiology of the case.

REFERENCES

1. El-Saggan A, Olofsson J, Krossnes B. Sinonasal schwannoma: Two reports and review of literature. *Int Congr Ser* 2003;1240:503-7.
2. Jacopo G, Micaela I, Italo C, Luigi C, Laroocca LM, Gaetano P. Atypical sinonasal Schwannomas: A difficult diagnostic challenge. *Auris Nasus Larynx* 2009;36:482-6.
3. Berlucchi M, Piazza C, Blanzuoli L, Battaglia G, Nicolai P. Schwannoma of the nasal septum: A case report with review of the literature. *Eur Arch Otorhinolaryngol* 2000;257:402-5.
4. Leu YS, Chang KC. Extracranial head and neck schwannomas: A review of 8 years experience. *Acta Otolaryngol* 2002;122:435-7.
5. Ohashi R, Wakayama N, Kawamoto M, Tsuchiya S, Okubo K. Solitary nasal schwannoma: Usefulness of CD34 and calretinin staining for distinction from histological mimics. *J Nippon Med Sch* 2013;80:300-6.
6. Hu J, Bao YY, Cheng KJ, Zhou SH, Ruan LX, Zheng ZJ. Computed tomography and pathological findings of five nasal neurilemmomas. *Head Neck Oncol* 2012;4:26.
7. Wada A, Matsuda H, Matsuoka K, Kawano T, Furukawa S, Tsukuda M. A case of schwannoma on the nasal septum. *Auris Nasus Larynx* 2001;28:173-5.
8. Colreavy MP, Lacy PD, Hughes J, Bouchier-Hayes D, Brennan P, O'Dwyer AJ, *et al.* Head and neck schwannomas – A 10 year review. *J Laryngol Otol* 2000;114:119-24.
9. Purohit JP, Sharma VK. Malignant schwannoma of nasal cavity. *Indian J Otolaryngol Head Neck Surg* 1997;49:62-3.
10. Rajagopal S, Kaushik V, Irion K, Herd ME, Bhatnagar RK. Schwannoma of the nasal septum. *Br J Radiol* 2006;79:e16-8.
11. Gupta R, Khurana N, Singh DK, Singh S. Schwannoma of nasal cavity with intracranial extension: A rare but interesting phenomenon in a benign neoplasm. *Indian J Pathol Microbiol* 2008;51:447-8.
12. Pagella F, Giourgos G, Matti E, Colombo A. An asymptomatic schwannoma of the nasal septum: Report of a unique case. *Ear Nose Throat J* 2009;88:1264-5.
13. Khnifies R, Fradis M, Brodsky A, Bajar J, Luntz M. Inferior turbinate schwannoma: Report of a case. *Ear Nose Throat J* 2006;85:384-5.
14. Ramavat A, Kumar R, Venkatarthikeyan C, Jain A, Deka RC. Modified lateral rhinotomy for fronto-ethmoid schwannoma in a child: A case report. *Cases J* 2010;3:64.
15. Pauna HF, Carvalho GM, Guimarães AC, Maunsell RC, Sakano E. Schwannoma of the nasal septum: Evaluation of unilateral nasal mass. *Braz J Otorhinolaryngol* 2013;79:403.
16. Hazarika P, Nayak DR, Pujary K, Rao L. Schwannoma of the nose and paranasal sinuses. *Indian J Otolaryngol Head Neck Surg* 2003;55:34-8.

How to cite this article: Mosalleum EM, Phillips VM. Schwannoma of the nasal cavity: A case report and a review. *Sudan Med Monit* 2015;10:27-30.

Source of Support: Nil. **Conflict of Interest:** None declared.